A MULTIMODAL APPROACH TO CONTROL OF MASSIVE HEMORRHAGE SECONDARY TO RECTAL CANCER

87M w/ colon cancer 30 yrs ago s/p chemo, CABGx3, TURP, sigmoid colectomy, L hemicolectomy

Unintended weight loss x 1 month → colonoscopy → **hematochezia**



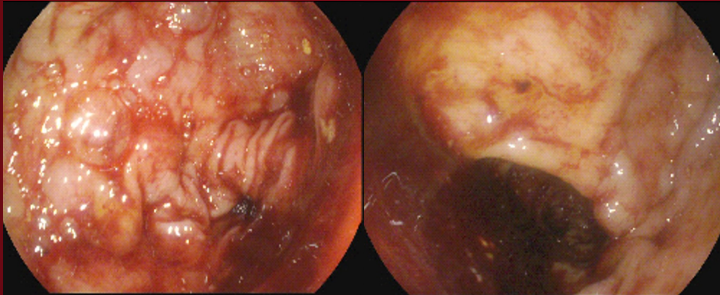

ICU admit, 2 PRBCs
CTA: 7cm rectal mass

Acute bleeding episode 24hs later:
CTA: hemorrhage from rectal mass



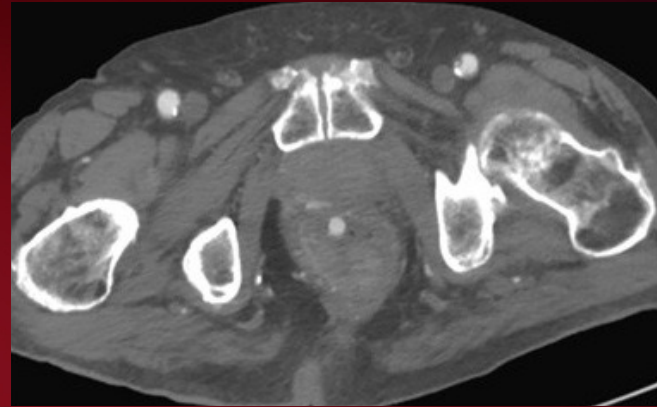

Brief cardiac arrest → ROSC in <1min
MTP: 10 PRBC, 8 FFP, 1 PLT

Emergent pelvic angio:

Active blush into rectum from multiple parasitized vessels



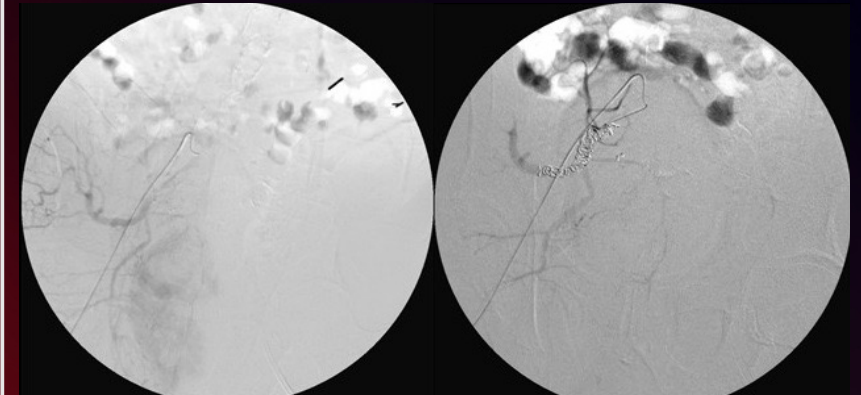

R internal iliac artery coil embolized
Short-course RT immediately post-angio

Kelly LS, Byun JK, Panetti RA, Mousavi M, Lenza C, Vossough-Teahan S, Kunac A.
East Orange Veterans Affairs New Jersey Health Care System

